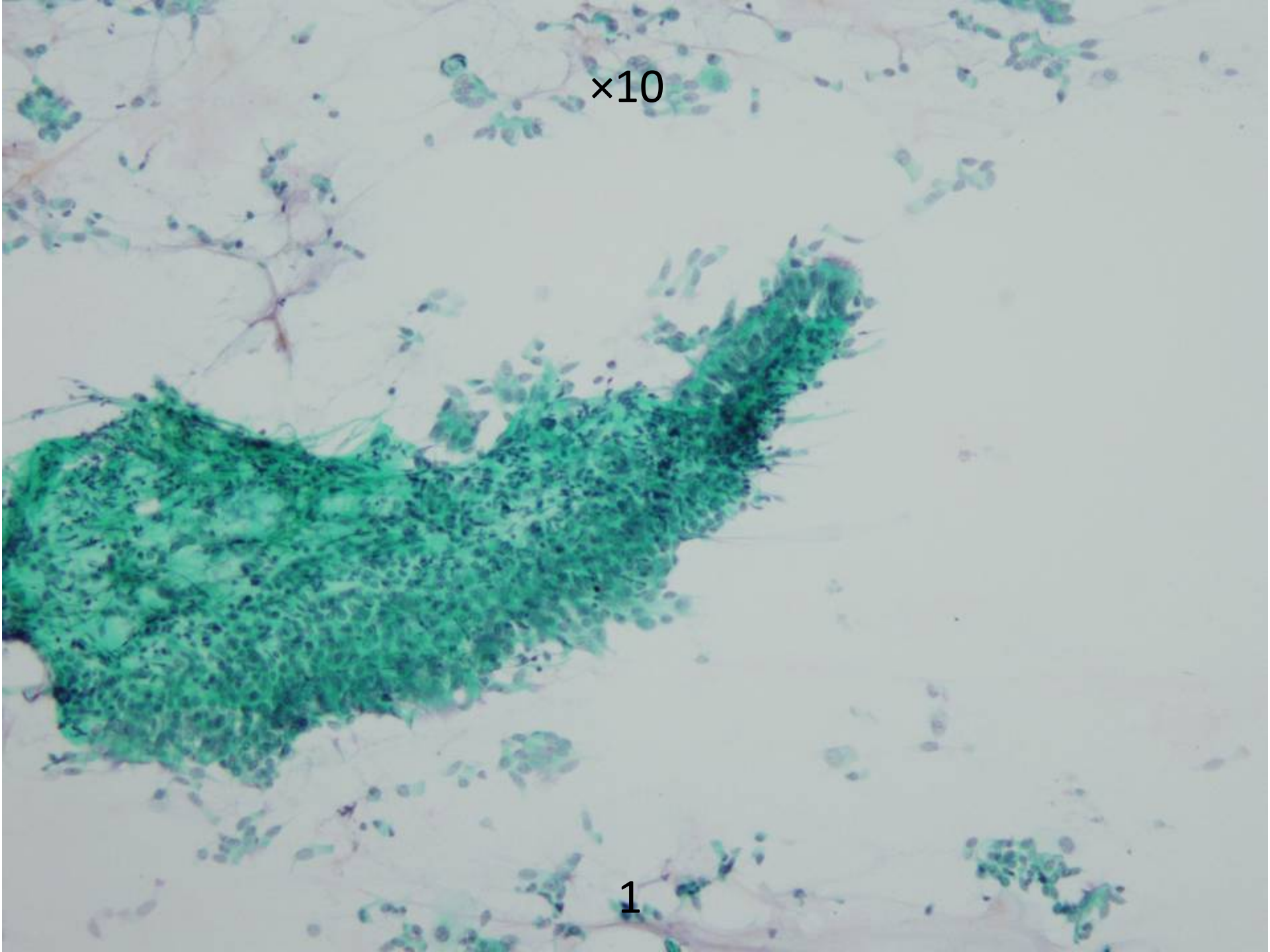
×10
1

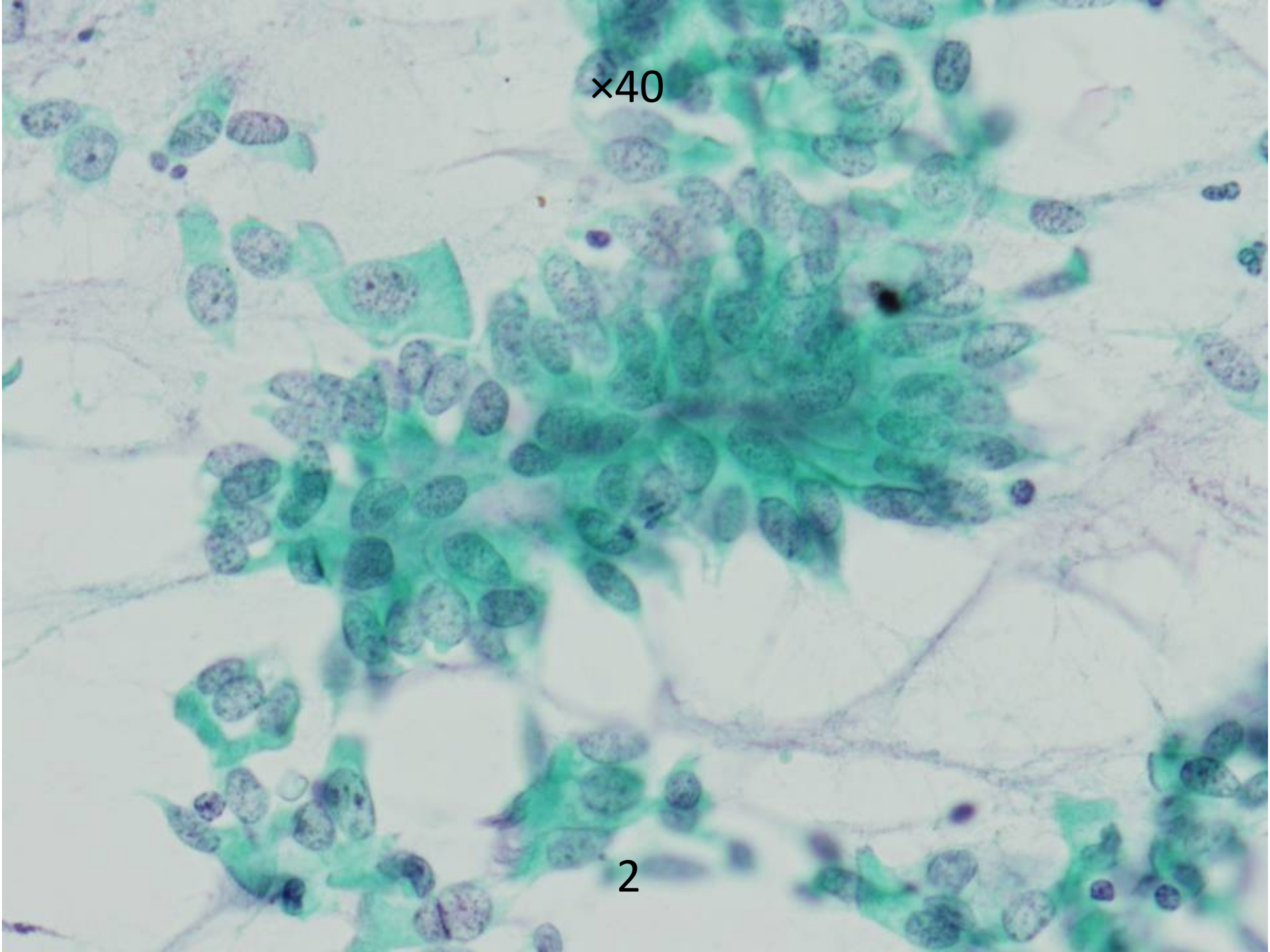
×40
2

×40

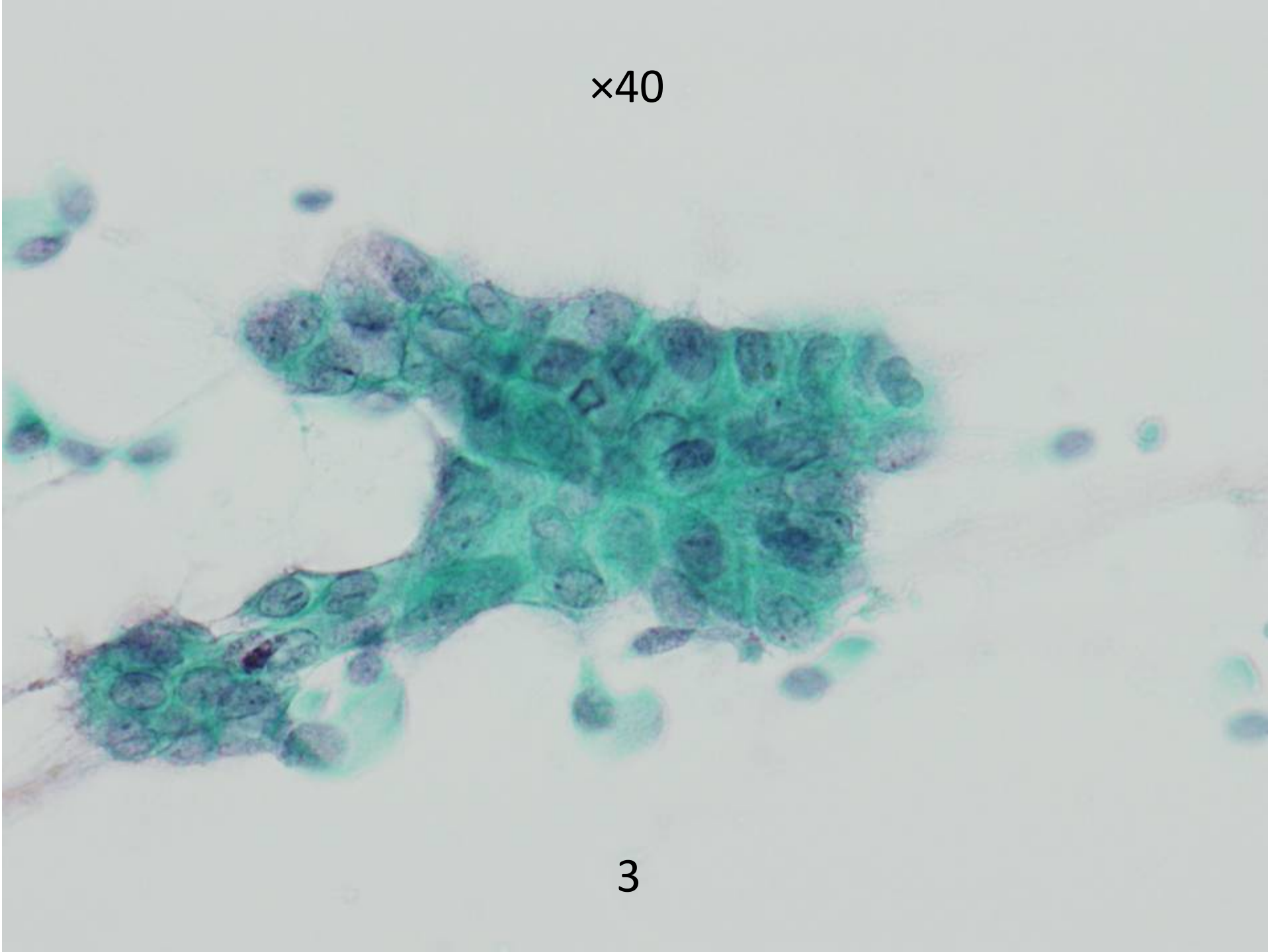

3

×40

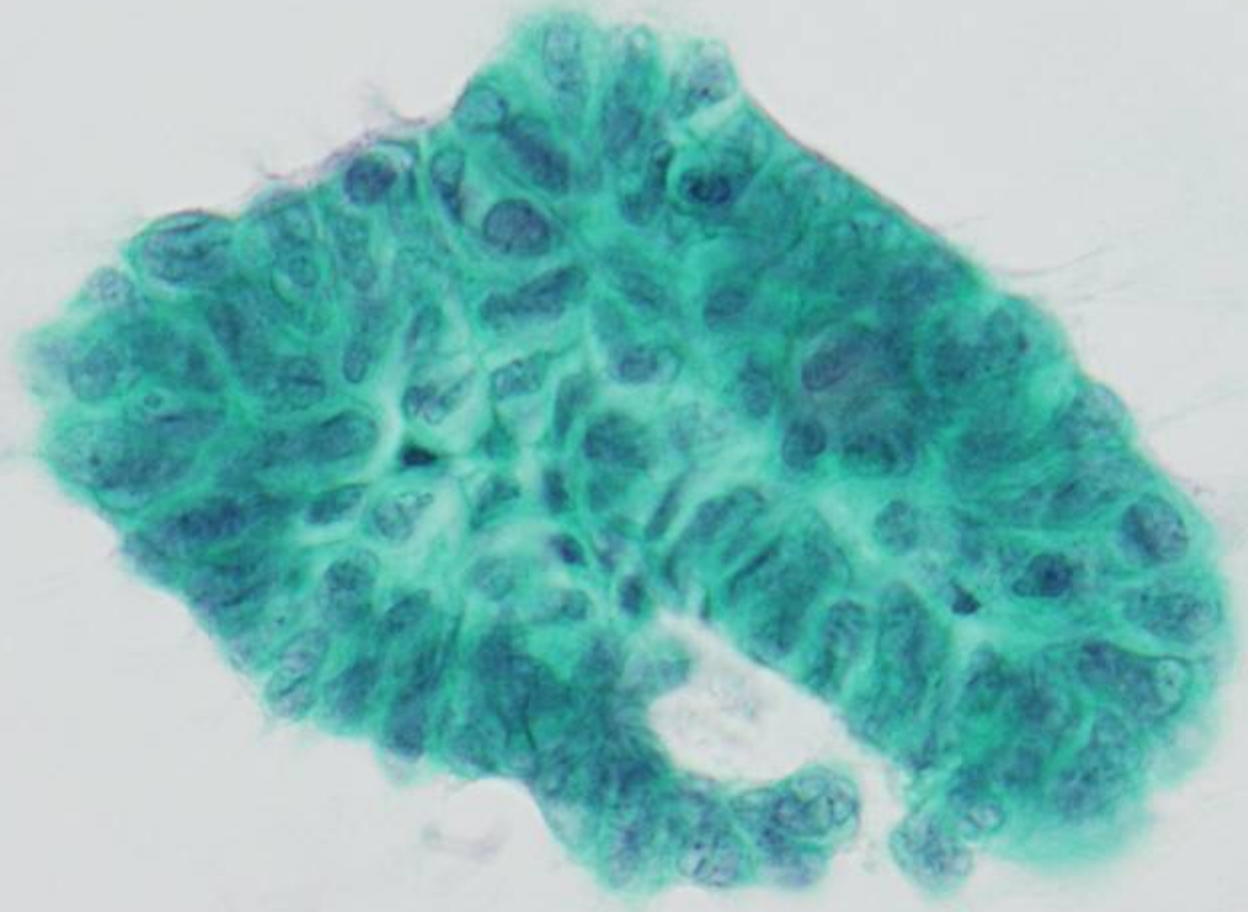

4

×40
5
200 μm

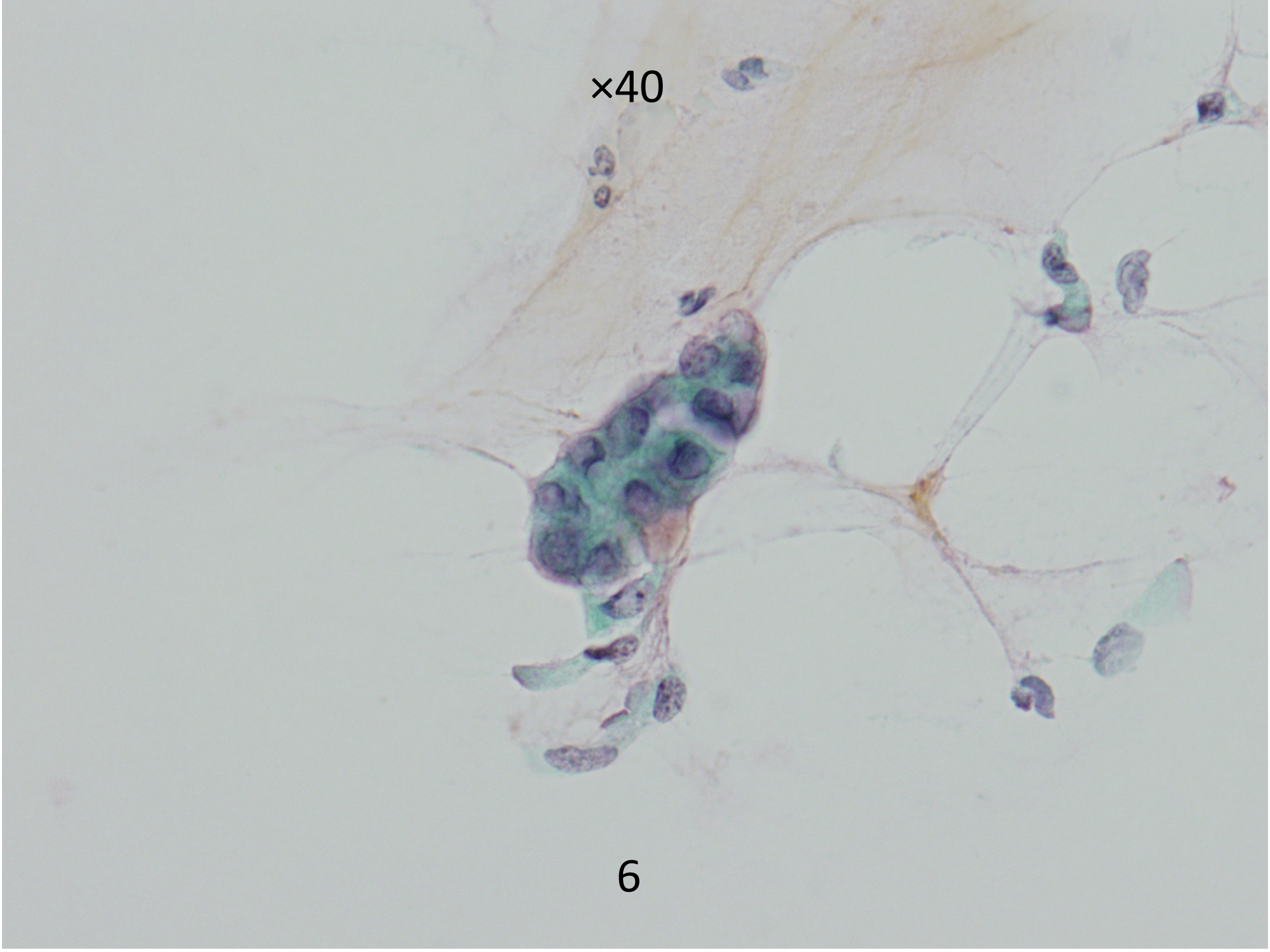

6

症例3　選択肢

1. 線毛円柱上皮
2. 杯細胞増生
3. カルチノイド腫瘍
4. 良性異型腺細胞
5. 腺癌