

【症例1】

年齡：80歲

性別：男性

採取材料：自然尿

主訴：血尿

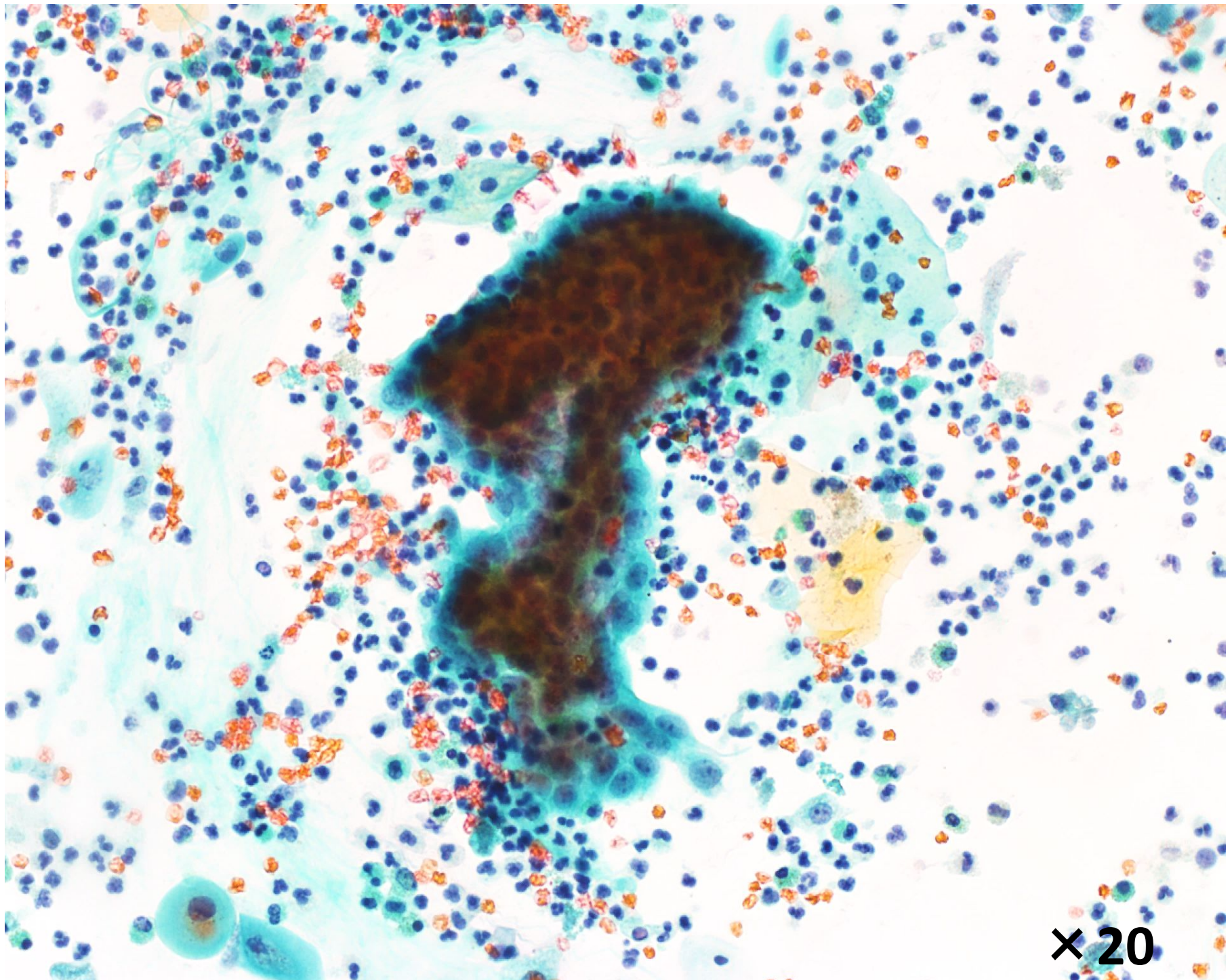

× 20



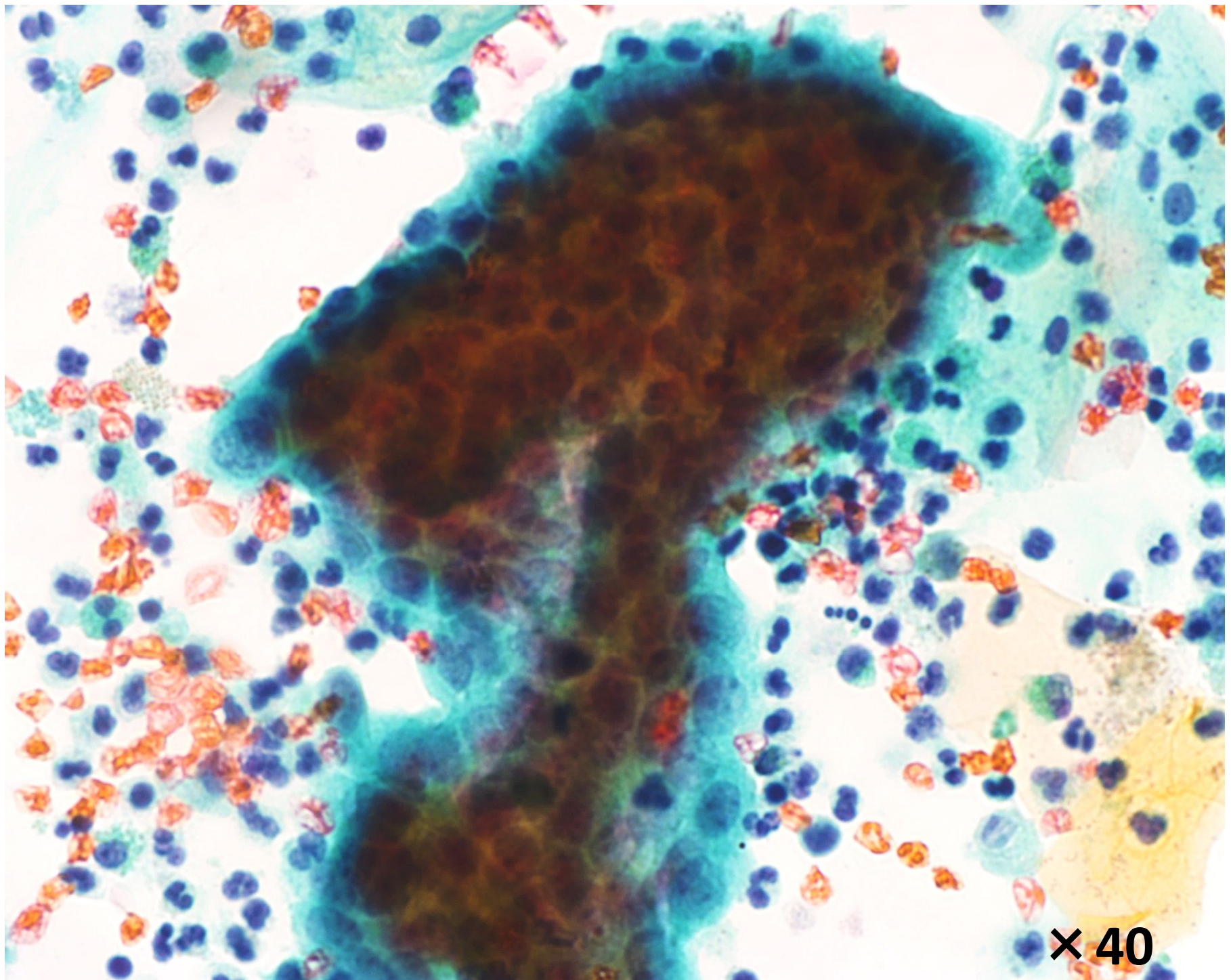

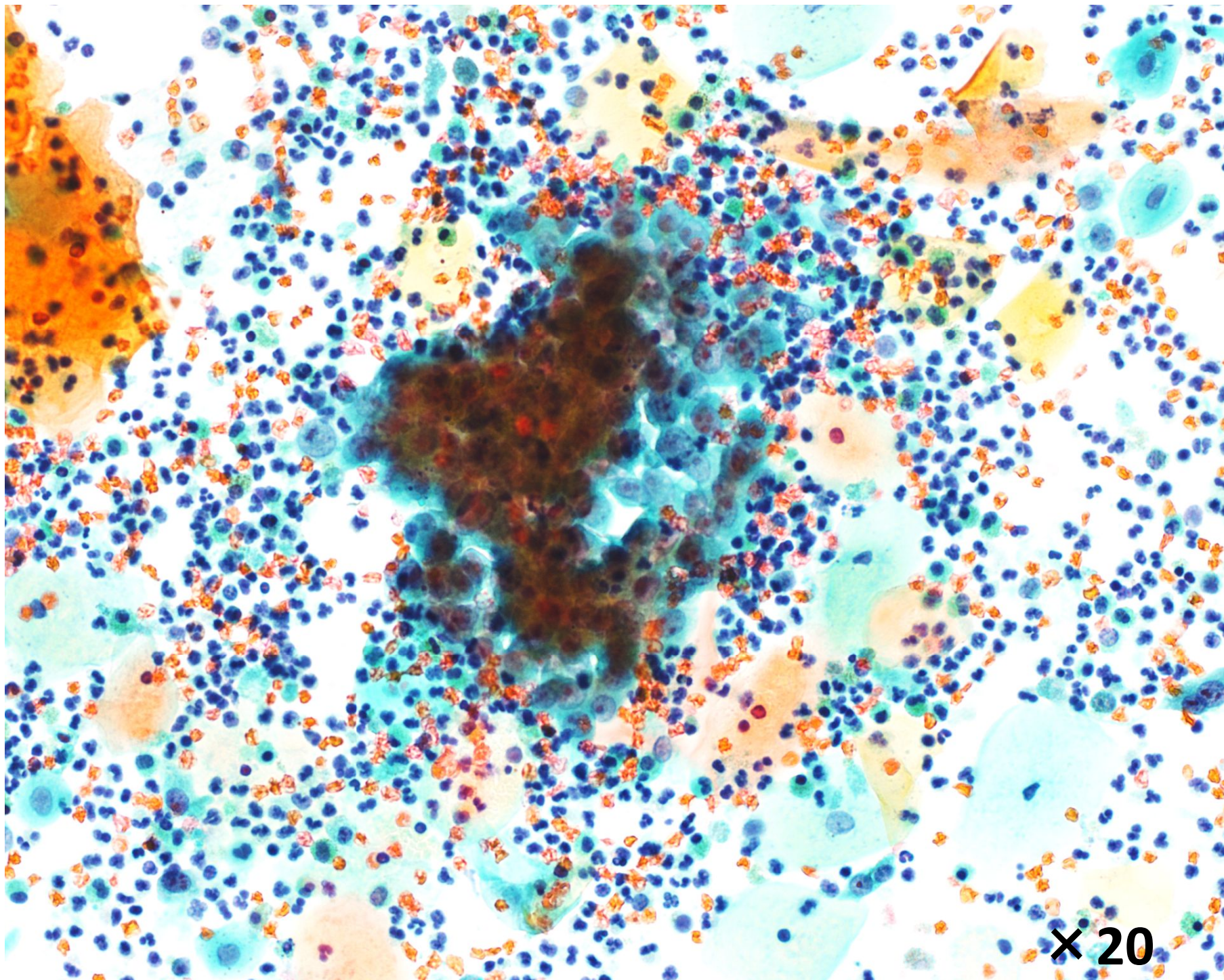

x 20



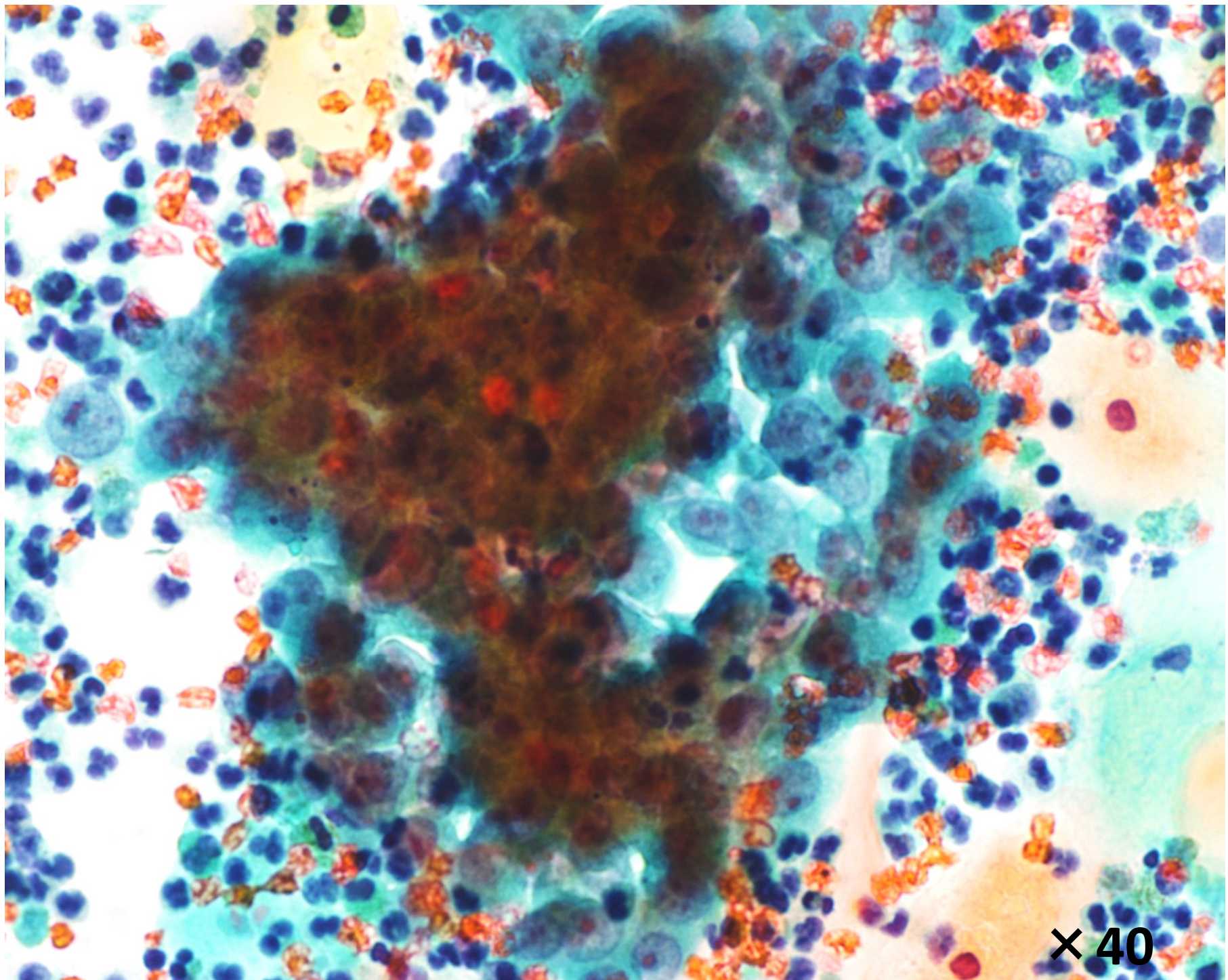

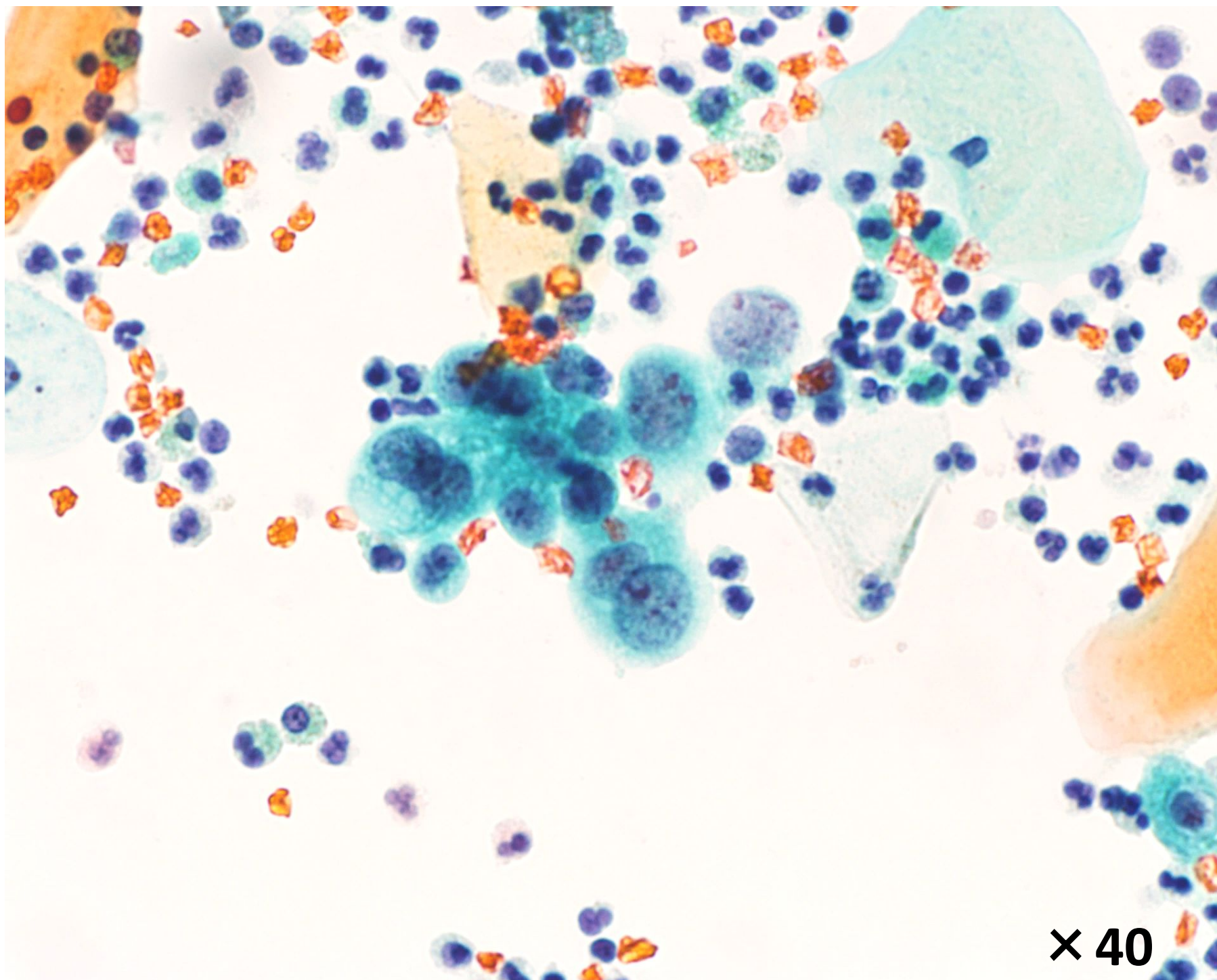

× 40





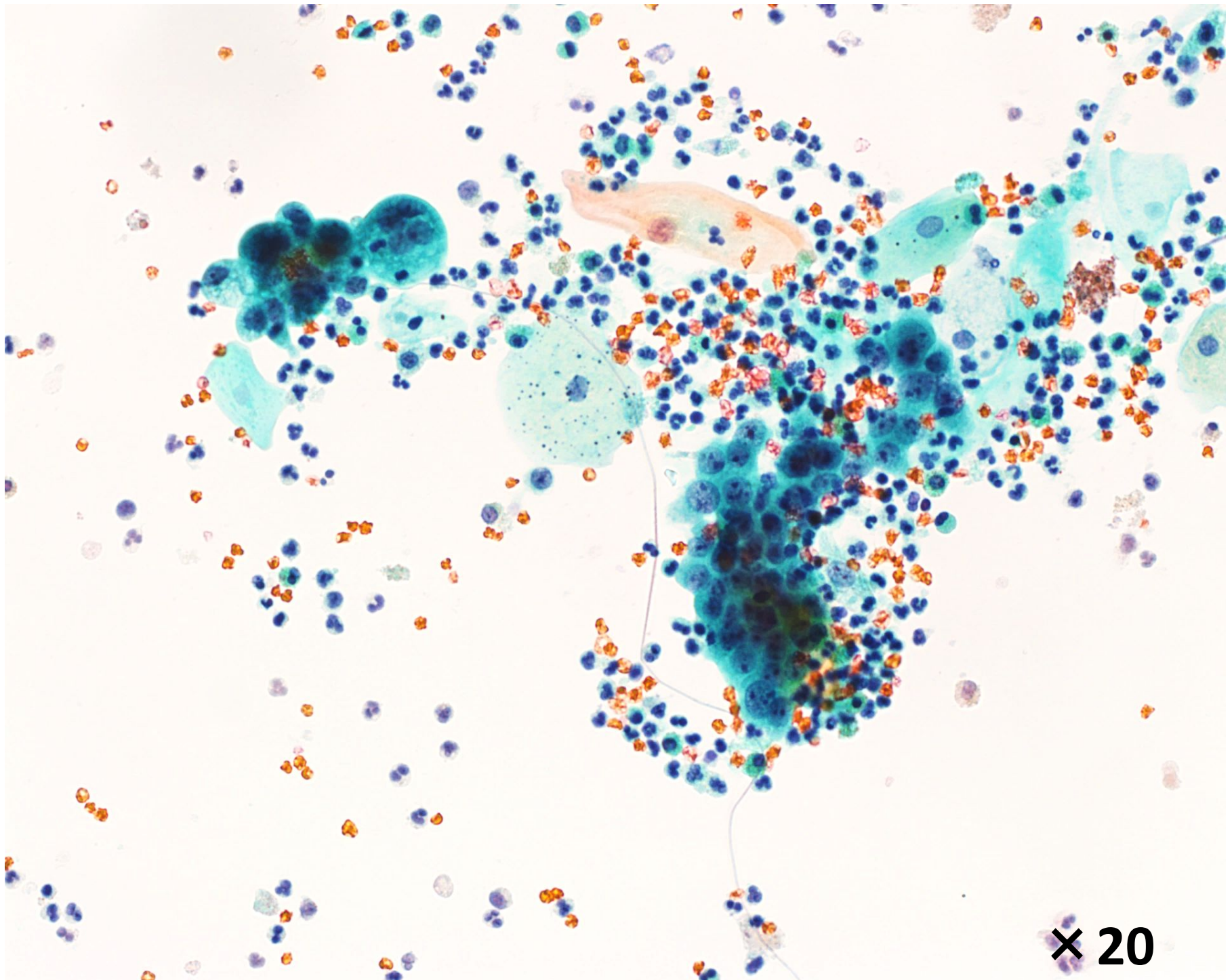

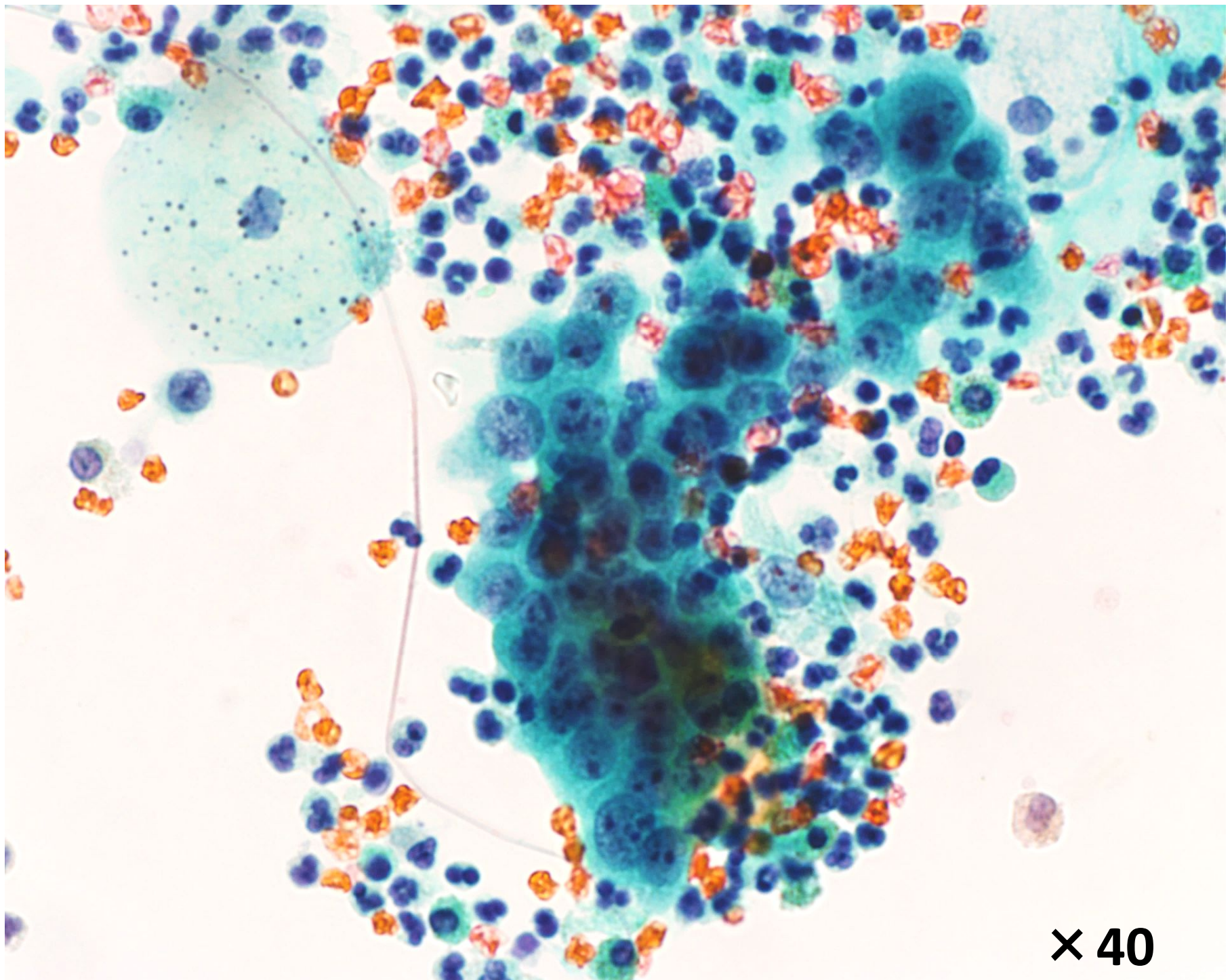

× 40





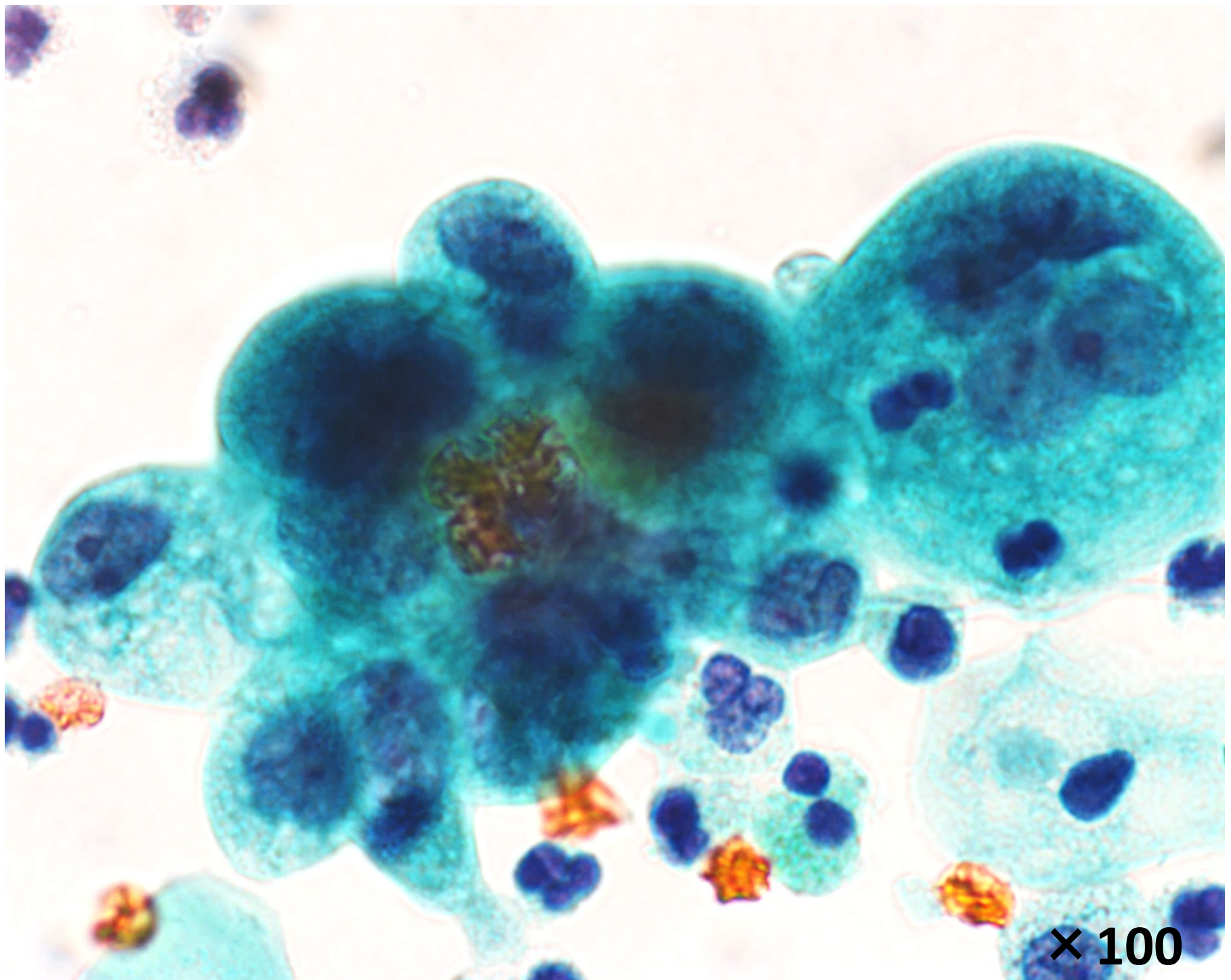

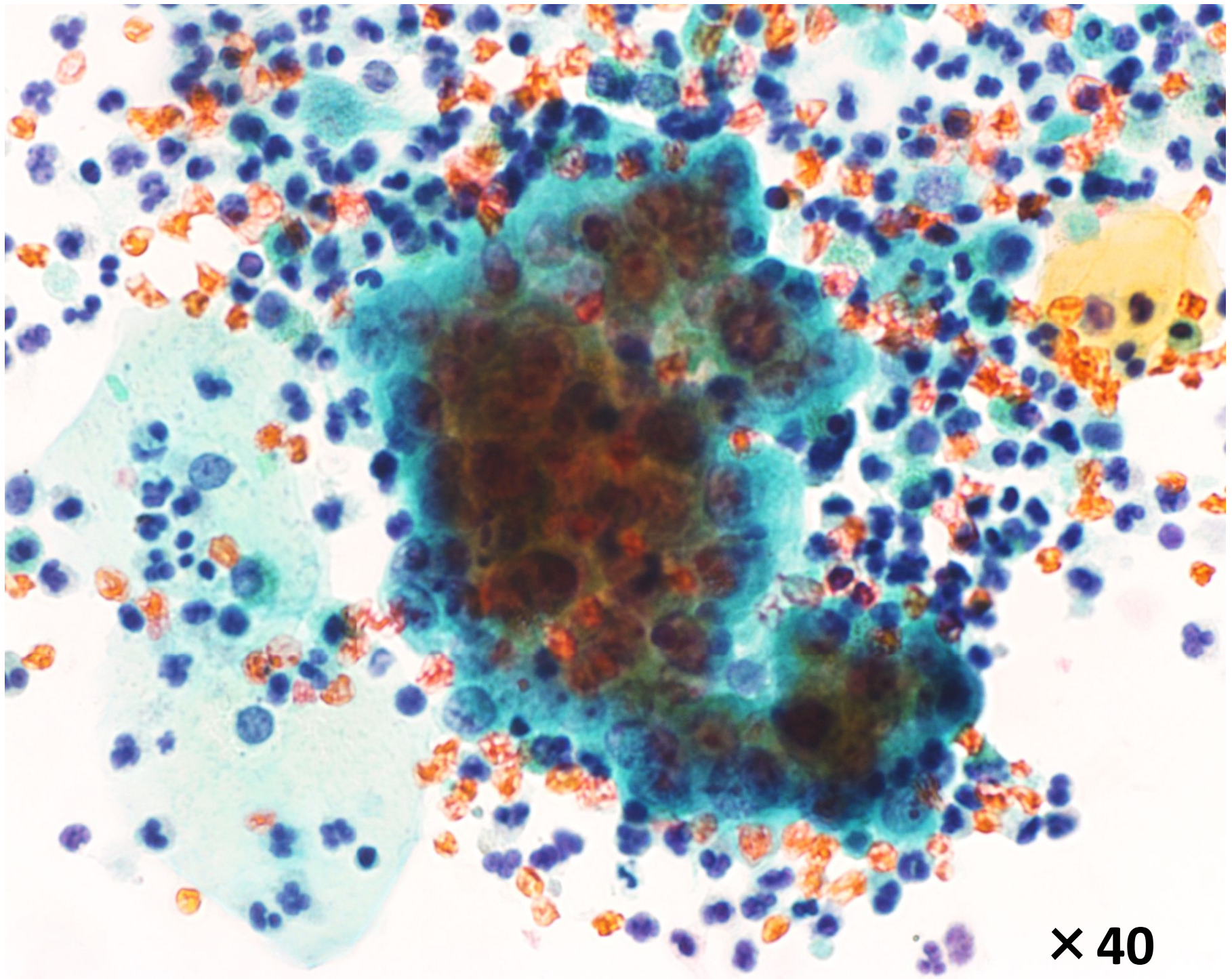

× 40

【選択肢】

- ①反応性異型細胞
- ②低異型度尿路上皮癌
- ③高異型度尿路上皮癌
- ④腎細胞癌